Figure 1

# ~~Delivery of Rho-antagonist tissue adhesive formulation.~~

1 A. ~~Application of tissue adhesive + Rho-antagonist to the injured spinal cord with a pipette.~~



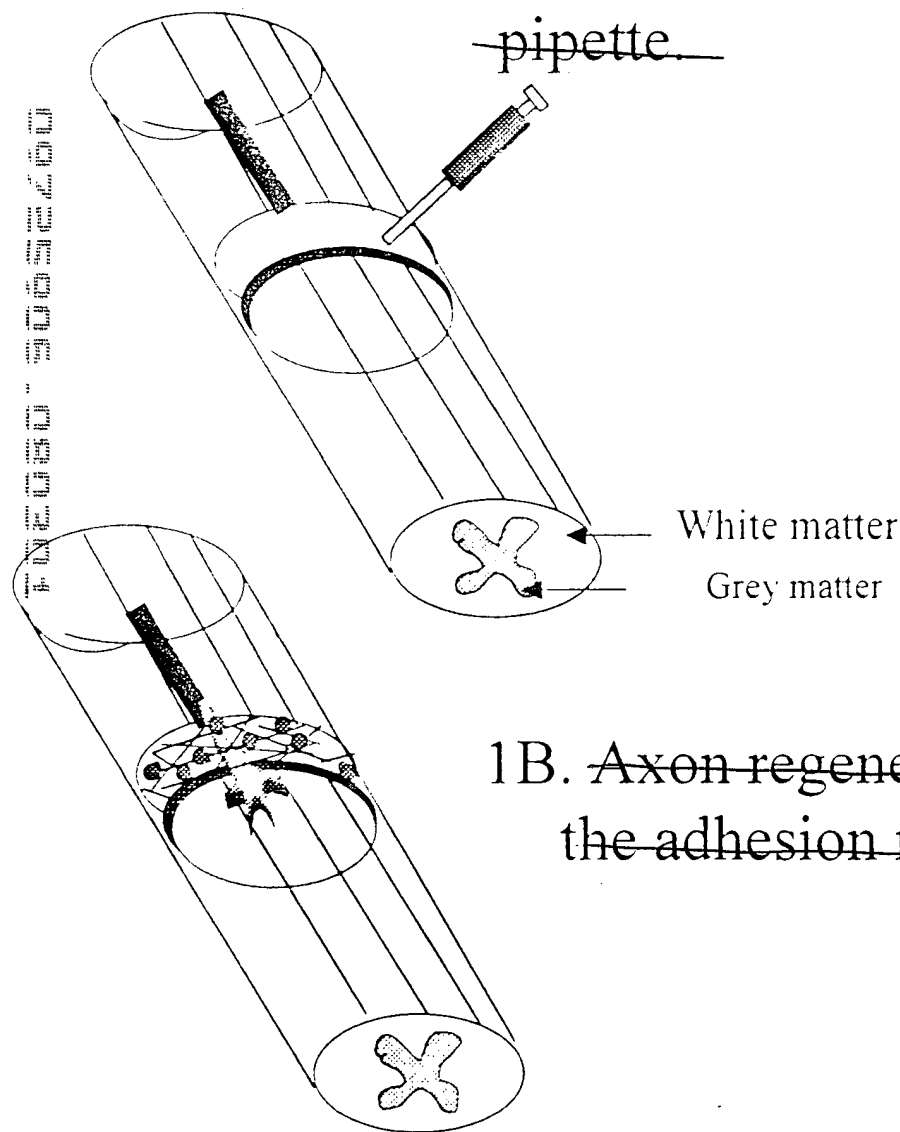

1 B. ~~Axon regeneration through the adhesion matrix + C3~~

Figure 2

# ~~Lesion of Corticospinal~~ ~~tract~~



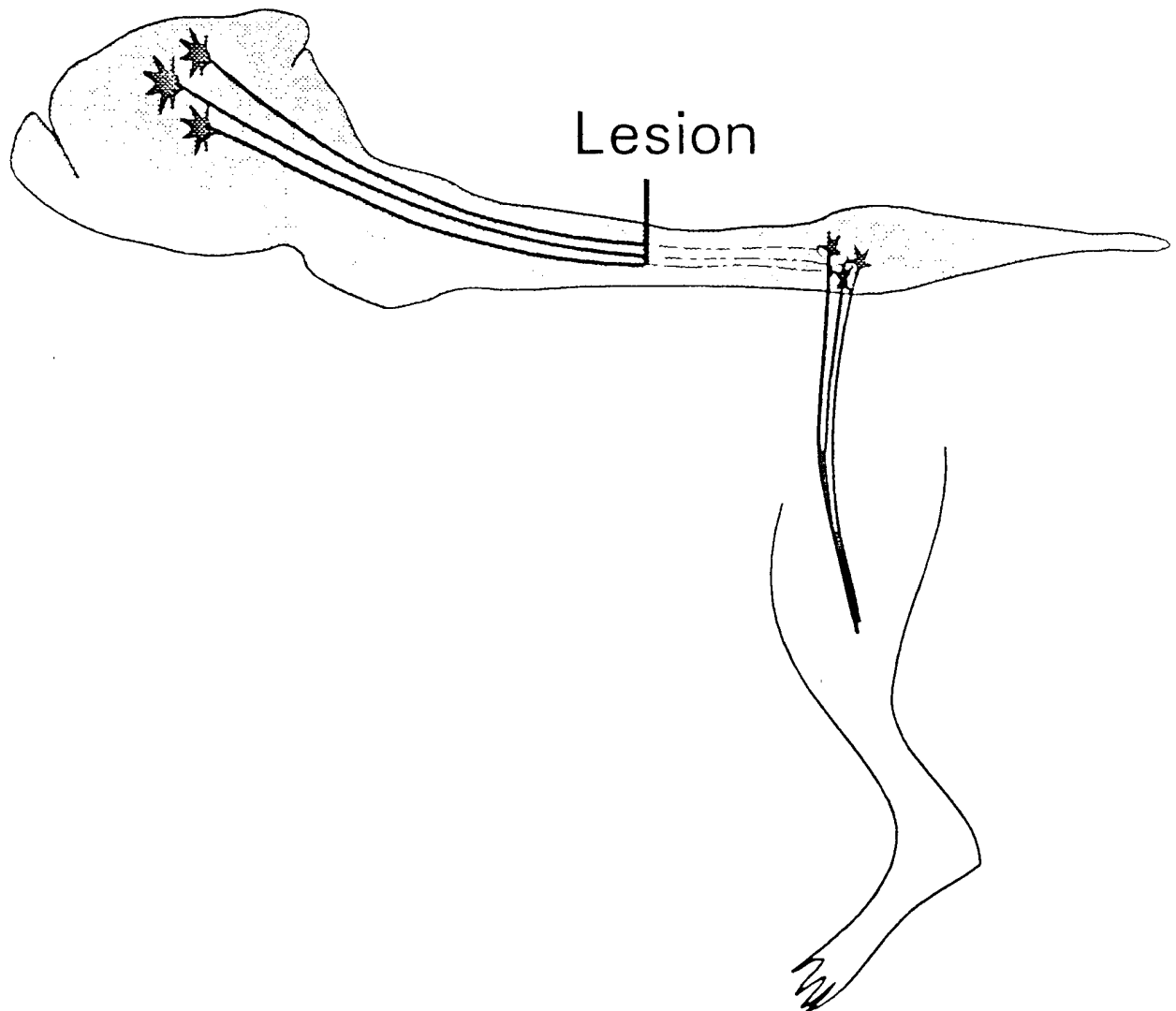

40000-90652200

Figure 3

~~Corticospinal tract lesion~~  
~~(untreated adult mice)~~

Axon retraction

Lesion



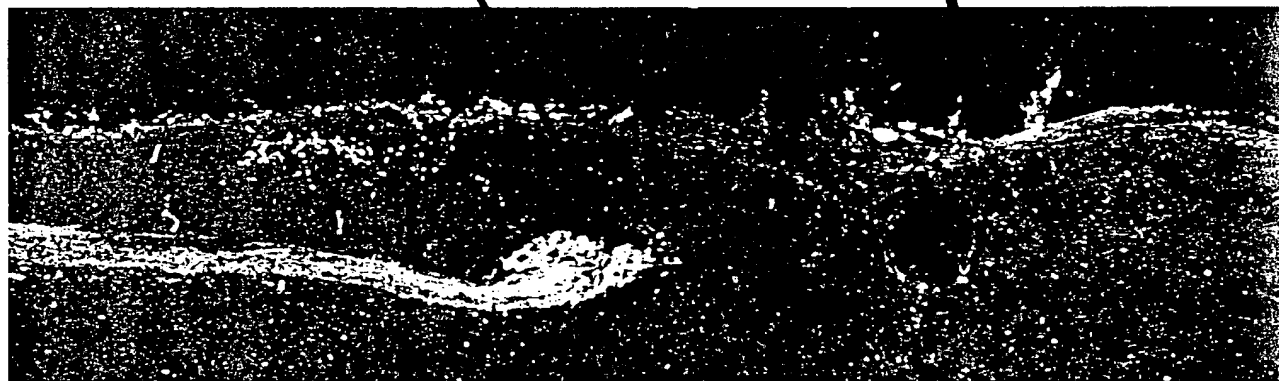

4000X 900000

~~Figure 4~~

Figure 4a



Figure 4b

Figure 4c

Figure 4d



# Figure 5: Effect of C3/fibrin treatment on injured corticospinal tract

Figure 5a

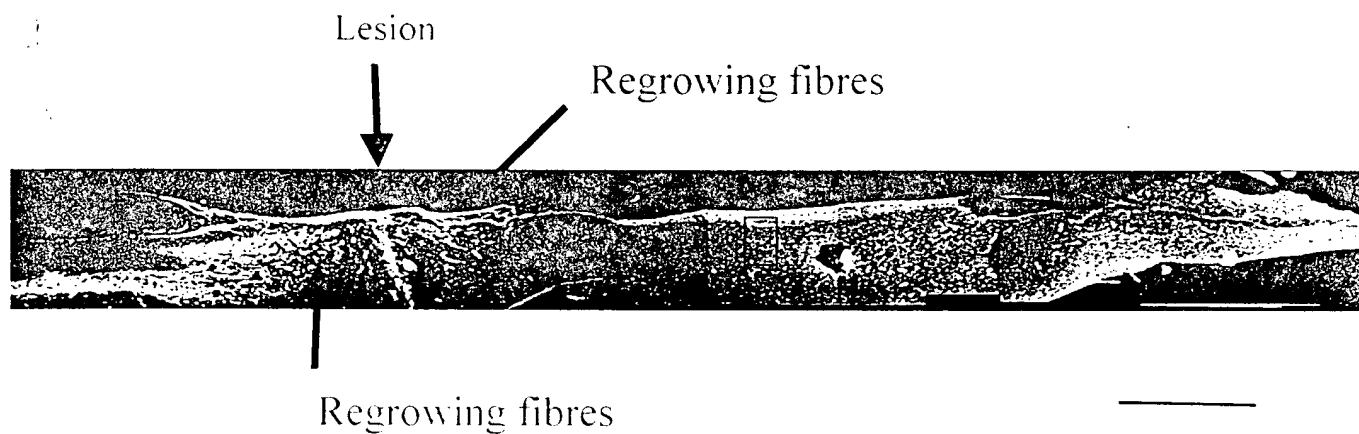

Figure 5b



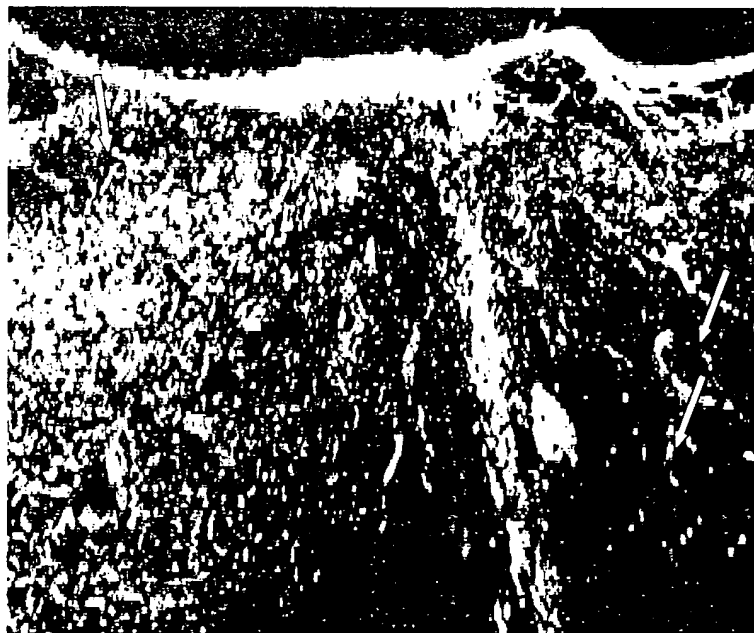

Figure 5c

Figure 6: C3-brin glue treated spinal cord

Figure 6A

Lesion



Figure 6B



FOE000-30652260

~~Figure 7: Early Functional recovery~~

Figure 7A



Figure 7b



Figure 10

~~Delivery of C3~~

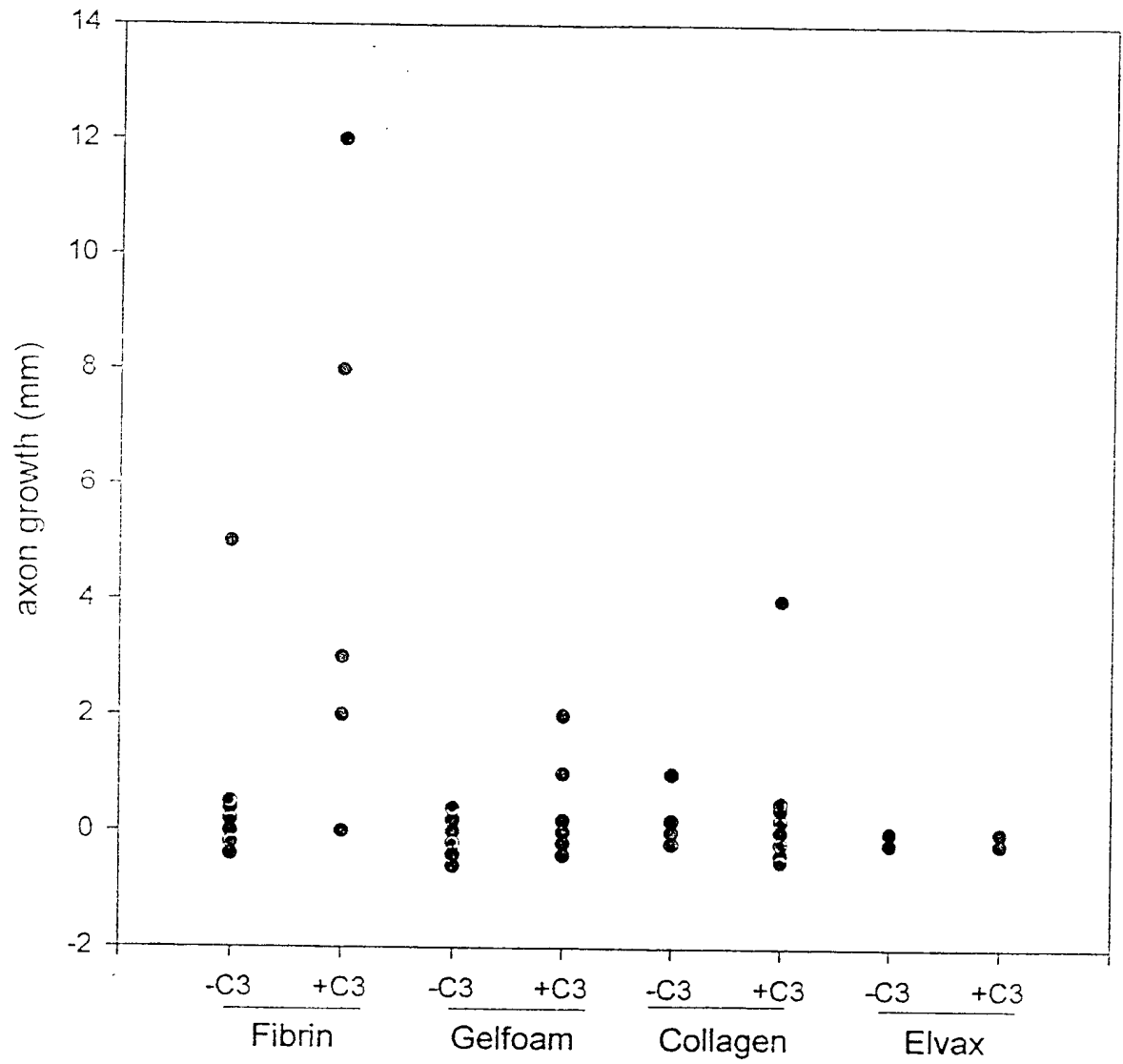

Figure 8

~~BBB tests show~~  
~~recovery after C3~~  
~~treatment~~

~~Locomotion studies group~~



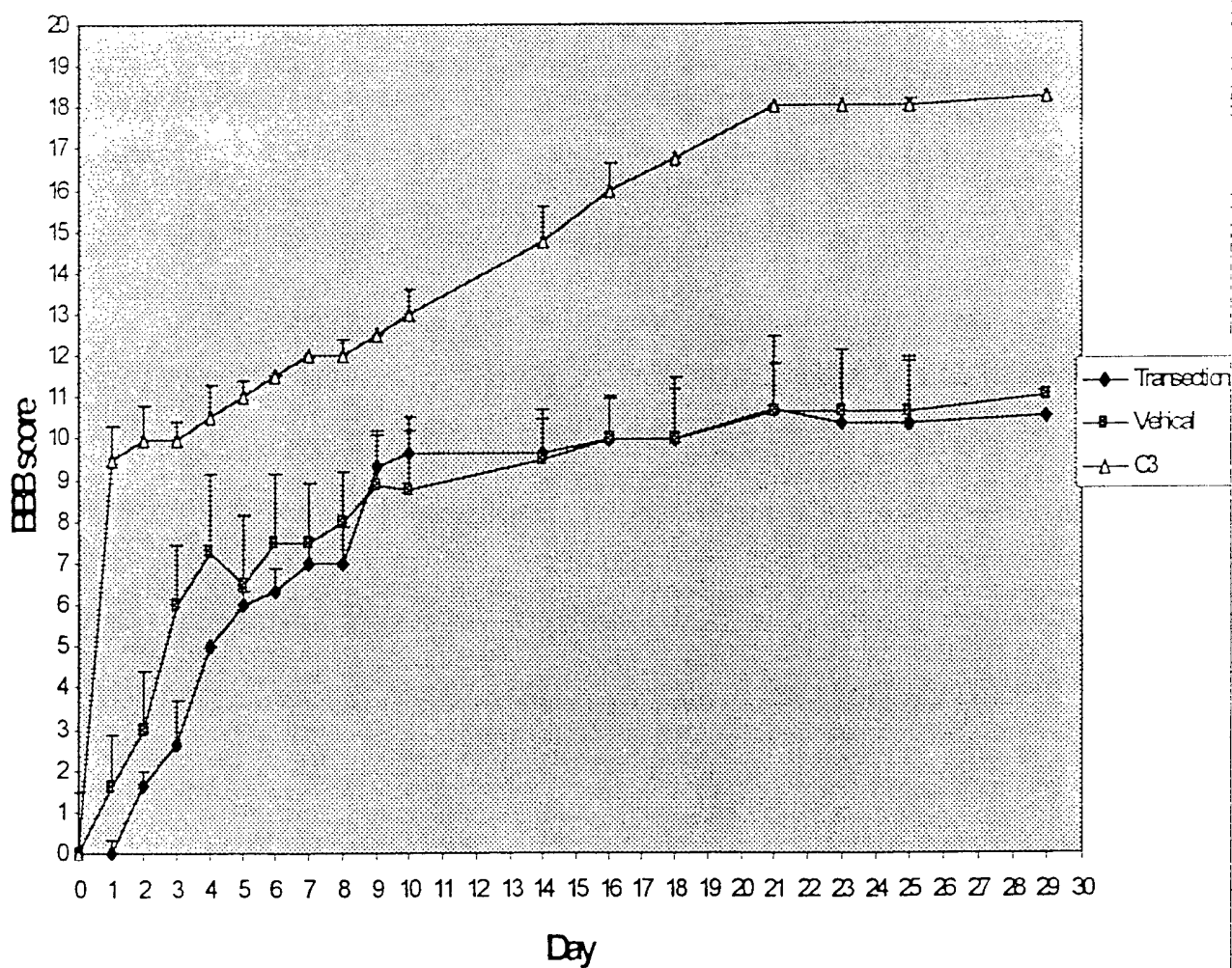

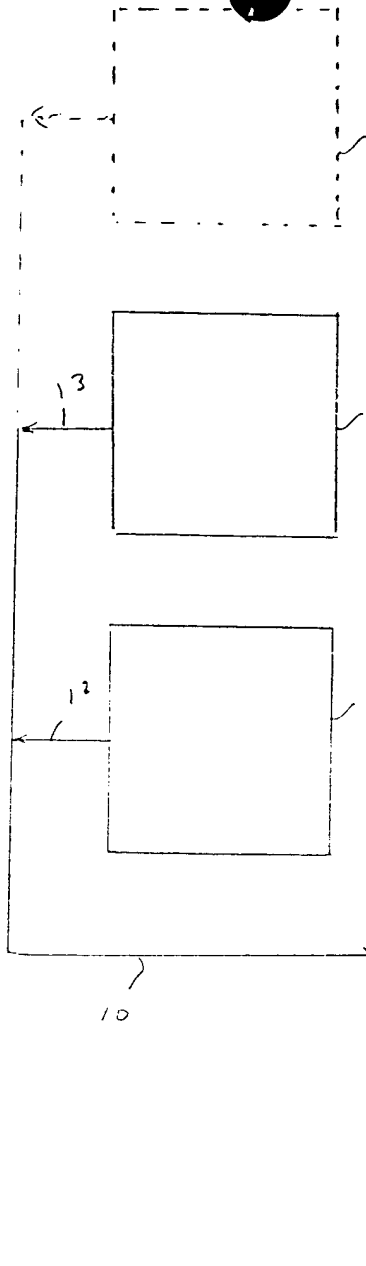

Figure 9

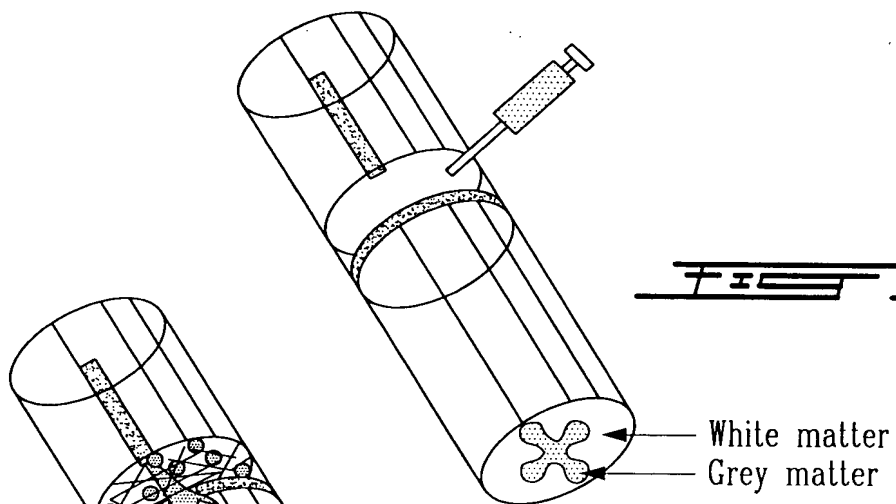

FIG. 1 A

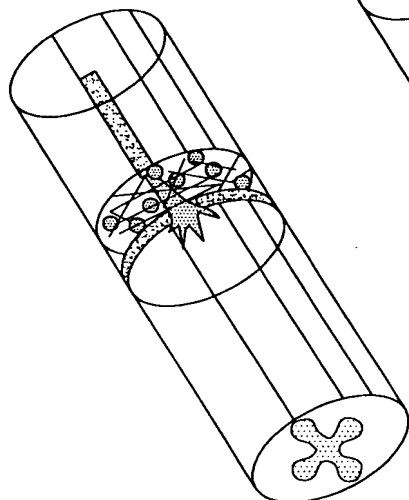

FIG. 1 B

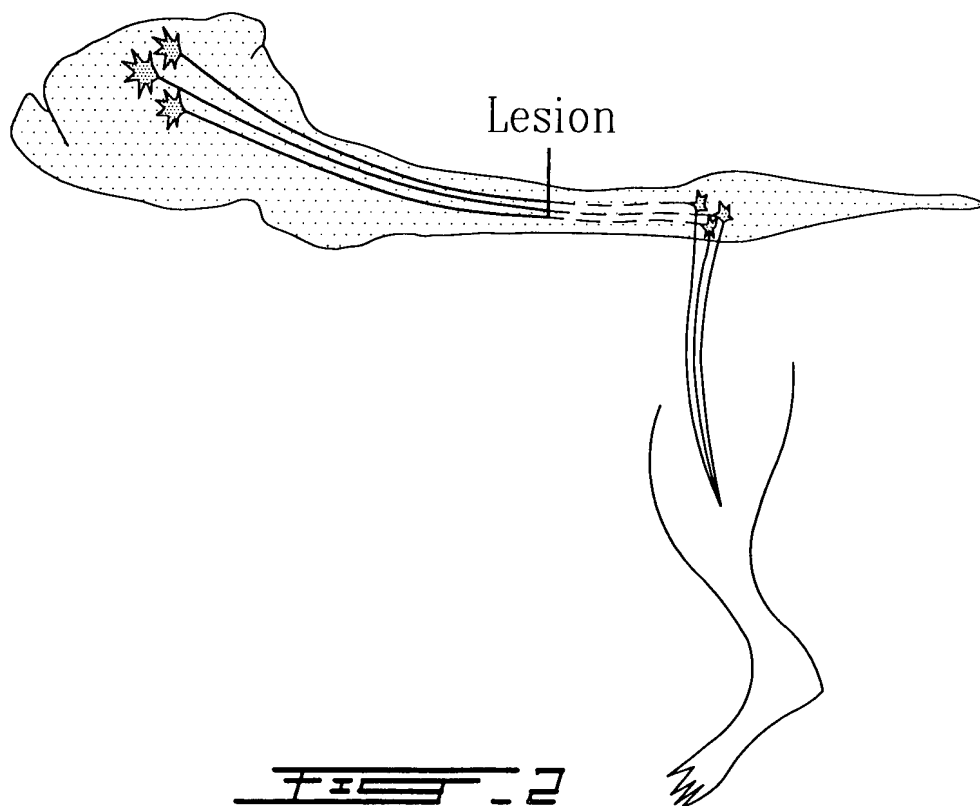

FIG. 2

00735000 000000

100



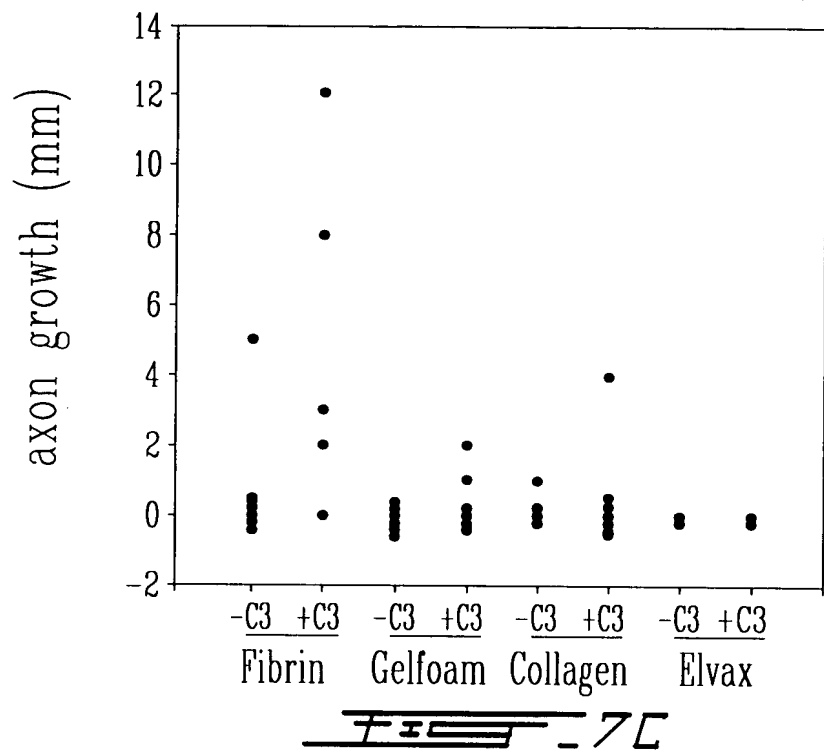

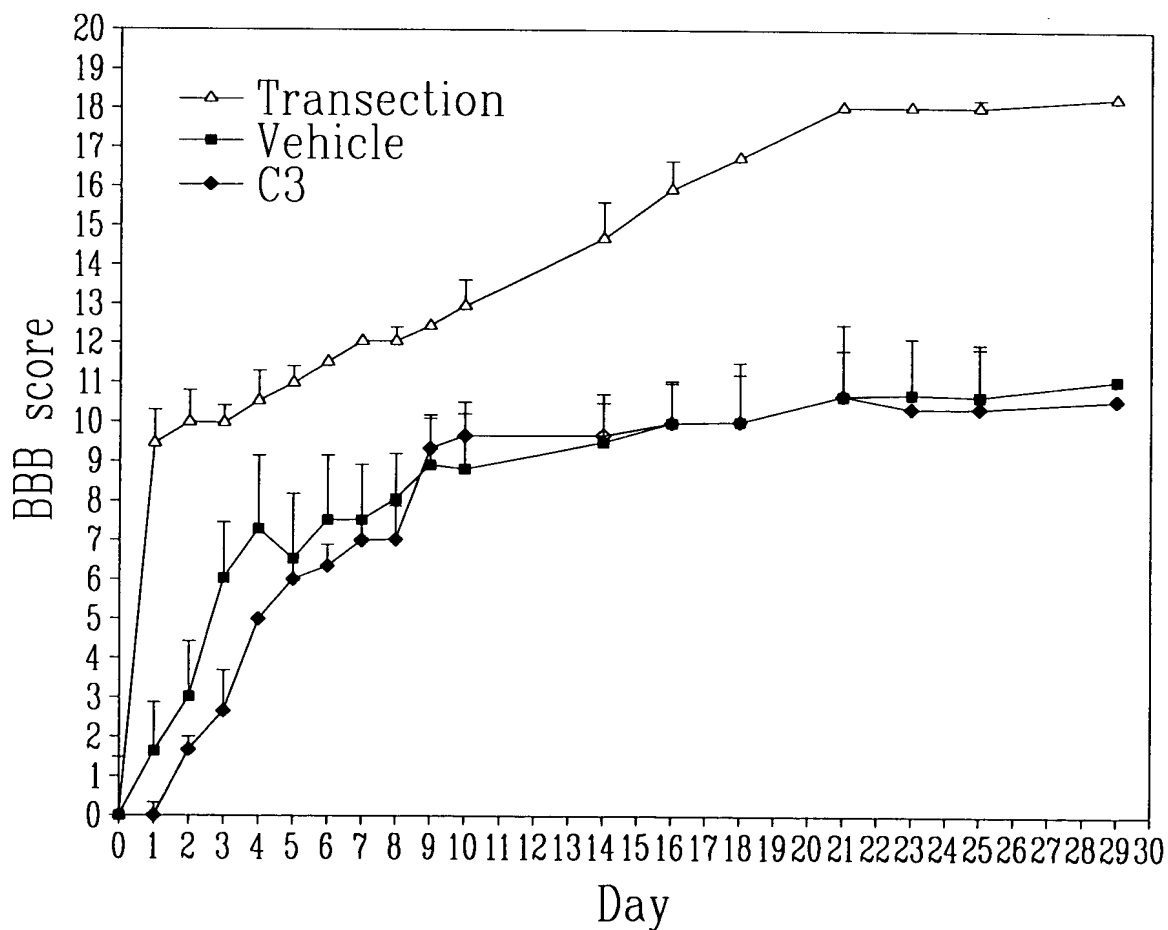

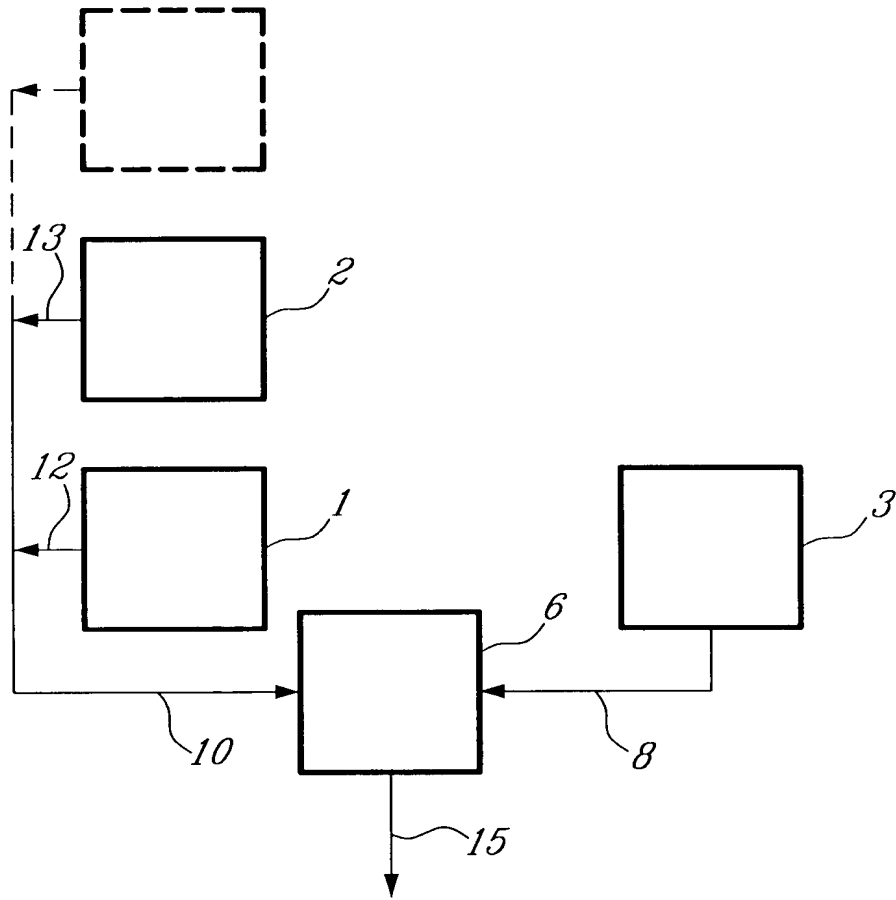

FIG. 9

**Axon retraction**

**Lesion**



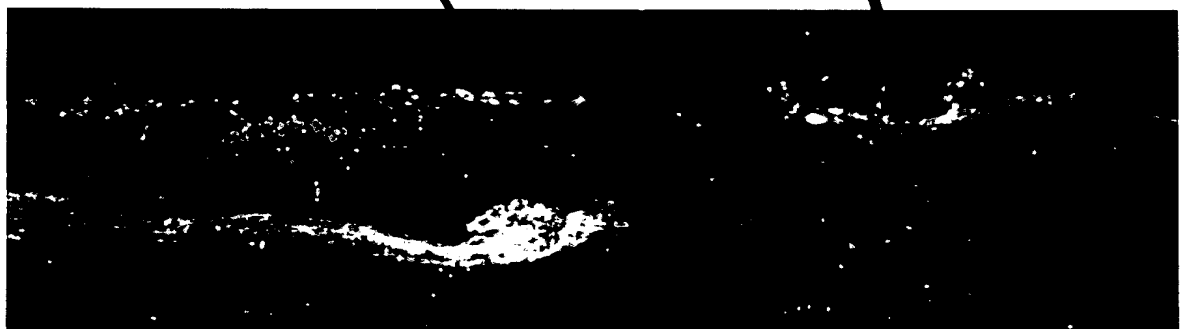

Fig. 3

A high-contrast, black and white image showing a dense, textured surface, possibly a wall or a large object, with a bright, irregular shape on the right side. The image is heavily degraded with noise and artifacts, making it difficult to discern specific details. The overall appearance is grainy and abstract, with a dark, mottled background and a bright, irregular shape on the right side.



Variable	Mean	Standard deviation	Minimum	Maximum	Skewness	Kurtosis
AGE	35.5	10.5	20	65	-0.1	3.2
SEX	0.5	0.5	0	1	0.0	3.0
EDUCATION	12.5	2.5	8	16	-0.2	3.1
INCOME	15.0	5.0	10	25	-0.3	3.3
OWNERSHIP	0.7	0.4	0	1	0.1	3.1
RENTAL	0.3	0.4	0	1	0.2	3.2
DEBT	0.6	0.5	0	1	0.0	3.0
LIQUIDITY	0.8	0.4	0	1	0.1	3.1
SAVING	0.9	0.3	0	1	0.1	3.1
CONSUMPTION	0.7	0.4	0	1	0.1	3.1
INVESTMENT	0.6	0.5	0	1	0.0	3.0
CHARACTERISTICS	0.5	0.5	0	1	0.0	3.0
DETERMINANTS	0.5	0.5	0	1	0.0	3.0
PERFORMANCE	0.5	0.5	0	1	0.0	3.0
ENVIRONMENT	0.5	0.5	0	1	0.0	3.0
GOVERNANCE	0.5	0.5	0	1	0.0	3.0
INSTITUTIONS	0.5	0.5	0	1	0.0	3.0
MARKETS	0.5	0.5	0	1	0.0	3.0
TECHNOLOGY	0.5	0.5	0	1	0.0	3.0
INNOVATION	0.5	0.5	0	1	0.0	3.0
COMPETITION	0.5	0.5	0	1	0.0	3.0
REGULATION	0.5	0.5	0	1	0.0	3.0
STANDARDS	0.5	0.5	0	1	0.0	3.0
ETHICS	0.5	0.5	0	1	0.0	3.0
VALUES	0.5	0.5	0	1	0.0	3.0
CULTURE	0.5	0.5	0	1	0.0	3.0
RELIGION	0.5	0.5	0	1	0.0	3.0
LANGUAGE	0.5	0.5	0	1	0.0	3.0
ETHNICITY	0.5	0.5	0	1	0.0	3.0
CASTE	0.5	0.5	0	1	0.0	3.0
RELIGION	0.5	0.5	0	1	0.0	3.0
LANGUAGE	0.5	0.5	0	1	0.0	3.0
ETHNICITY	0.5	0.5	0	1	0.0	3.0
CASTE	0.5	0.5	0	1	0.0	3.0
RELIGION	0.5	0.5	0	1	0.0	3.0
LANGUAGE	0.5	0.5	0	1	0.0	3.0
ETHNICITY	0.5	0.5	0	1	0.0	3.0
CASTE	0.5	0.5	0	1	0.0	3.0
RELIGION	0.5	0.5	0	1	0.0	3.0
LANGUAGE	0.5	0.5	0	1	0.0	3.0
ETHNICITY	0.5	0.5	0	1	0.0	3.0
CASTE	0.5	0.5	0	1	0.0	3.0
RELIGION	0.5	0.5	0	1	0.0	3.0
LANGUAGE	0.5	0.5	0	1	0.0	3.0
ETHNICITY	0.5	0.5	0	1	0.0	3.0
CASTE	0.5	0.5	0	1	0.0	3.0
RELIGION	0.5	0.5	0	1	0.0	3.0
LANGUAGE	0.5	0.5	0	1	0.0	3.0
ETHNICITY	0.5	0.5	0	1	0.0	3.0
CASTE	0.5	0.5	0	1	0.0	3.0
RELIGION	0.5	0.5	0	1	0.0	3.0
LANGUAGE	0.5	0.5	0	1	0.0	3.0
ETHNICITY	0.5	0.5	0	1	0.0	3.0
CASTE	0.5	0.5	0	1	0.0	3.0
RELIGION	0.5	0.5	0	1	0.0	3.0
LANGUAGE	0.5	0.5	0	1	0.0	3.0
ETHNICITY	0.5	0.5	0	1	0.0	3.0
CASTE	0.5	0.5	0	1	0.0	3.0
RELIGION	0.5	0.5	0	1	0.0	3.0
LANGUAGE	0.5	0.5	0	1	0.0	3.0
ETHNICITY	0.5	0.5	0	1	0.0	3.0
CASTE	0.5					

007246005 08704  
"00000" 50050200

↓



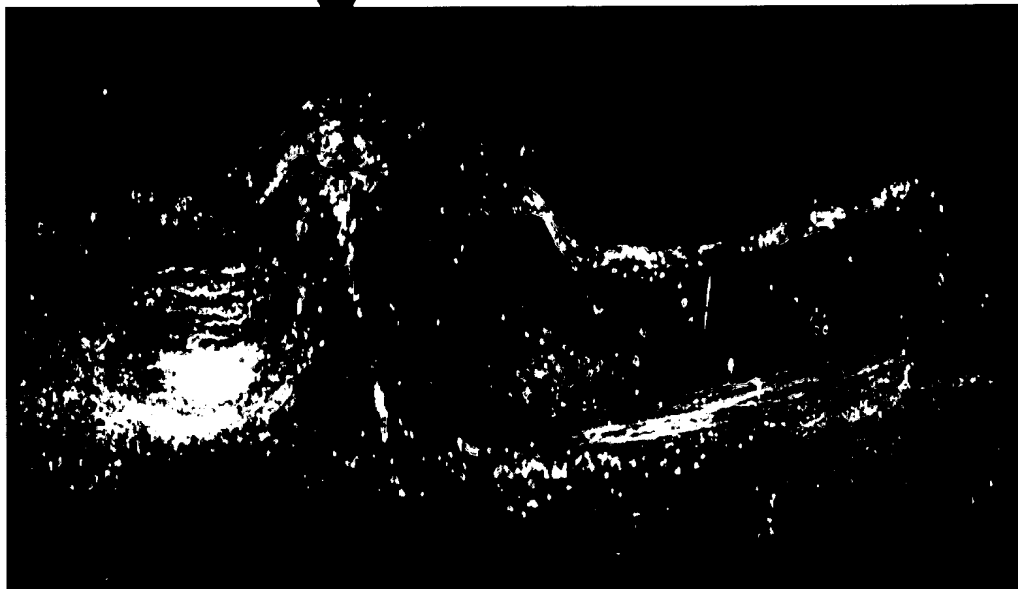

FILE - 6A



FILE 68

